

Anatomo-functional correspondence in the superior temporal sulcus

C. Bodin, Sylvain Takerkart, P. Belin, O. Coulon

▶ To cite this version:

C. Bodin, Sylvain Takerkart, P. Belin, O. Coulon. Anatomo-functional correspondence in the superior temporal sulcus. Brain Structure and Function, 2018, 223 (1), pp.221 - 232. 10.1007/s00429-017-1483-2 . hal-01777891

HAL Id: hal-01777891 https://amu.hal.science/hal-01777891

Submitted on 4 May 2018 $\,$

HAL is a multi-disciplinary open access archive for the deposit and dissemination of scientific research documents, whether they are published or not. The documents may come from teaching and research institutions in France or abroad, or from public or private research centers. L'archive ouverte pluridisciplinaire **HAL**, est destinée au dépôt et à la diffusion de documents scientifiques de niveau recherche, publiés ou non, émanant des établissements d'enseignement et de recherche français ou étrangers, des laboratoires publics ou privés.

Anatomo-functional correspondence in the superior temporal sulcus

C. Bodin^{1,2} · S. Takerkart¹ · P. Belin^{1,2,3,4} · O. Coulon^{1,2}

Abstract The superior temporal sulcus (STS) is an intriguing region both for its complex anatomy and for the multiple functions that it hosts. Unfortunately, most studies explored either the functional organization or the anatomy of the STS only. Here, we link these two aspects by investigating anatomo-functional correspondences between the voice-sensitive cortex (Temporal Voice Areas) and the STS depth. To do so, anatomical and functional scans of 116 subjects were processed such as to generate individual surface maps on which both depth and functional voice activity can be analyzed. Individual depth profiles of manually drawn STS and functional profiles from a voice localizer (voice > non-voice) maps were extracted and compared to assess anatomo-functional correspondences. Three major results were obtained: first, the STS exhibits a highly significant rightward depth asymmetry in its middle part. Second, there is an anatomo-functional correspondence between the location of the voice-sensitive peak and

C. Bodin clementine.bodin@univ-amu.fr

- ¹ Institut de Neurosciences de la Timone, CNRS UMR7289, Aix-Marseille Université, Marseille, France
- ² Institute for Language, Communication and the Brain, Aix-Marseille Université, Marseille, France
- ³ Centre for Cognitive Neuroimaging, Institute of Neuroscience and Psychology, University of Glasgow, Glasgow, UK
- ⁴ International Laboratories for Brain, Music and Sound, Department of Psychology, University of Montréal, McGill University, Montreal, QC, Canada

the deepest point inside this asymmetrical region bilaterally. Finally, we showed that this correspondence was independent of the gender and, using a machine learning approach, that it existed at the individual level. These findings offer new perspectives for the understanding of anatomo-functional correspondences in this complex cortical region.

Keywords STS · Anatomo-functional · Sulcal depth · Temporal voice areas

Introduction

Given the key role that voice plays in human communication, it is not surprising to find, in our brain, areas preferentially activated when we perceive voices. These temporal voice areas (TVA) are located along the superior temporal gyrus/sulcus (STG/STS) bilaterally (Belin et al. 2000). They show greater response to vocal sounds, whether they carry speech or not, than to other categories of non-vocal sounds. Despite the great reproducibility of these results using the voice localizer paradigm (Belin et al. 2002; Charest et al. 2013; Ethofer et al. 2012; Kreifelts et al. 2009; Latinus et al. 2013; Pernet et al. 2015), it appears from individual maps that the location of voicesensitive peaks varies considerably across subjects. However, recent evidence using cluster analysis suggests that individual functional peaks can be organized, almost symmetrically, in three bilateral "voice patches" distributed antero-posteriorly along the STG/STS (Pernet et al. 2015). These patches exhibit distinct levels of activity (Belin et al. 2000; Pernet et al. 2015), and density (Pernet et al. 2015): bilateral middle patches located near the Heschl's gyrus were those having the highest intensity level, which is consistent with initial findings (Belin et al. 2000). In contrast, the right posterior patch showed the highest cluster density, indicating a high concentration of individual peaks in this location that interestingly seems to correspond to the deepest region of the STS (Pernet et al. 2015). However, no study until now has revealed clear anatomical landmarks that could indicate the location of voice-sensitive regions.

At a basic level of description, the STS is described as a long fold divided into an anterior horizontal trunk section (from the temporal pole to the temporo-parietal junction) and posterior ascending branches. This rough subdivision has been found useful by previous authors to investigate anatomo-functional correspondences in the STS. Kreifelts et al. (2009) observed that the locus of audiovisual integration of emotional stimuli falls at the bifurcation of the posterior branches. In addition to relying on anatomical features, this was the first study to highlight a functional subdivision of the STS. More recently, Sun et al. (2015) explored the individual variability and found that subjects having a longer STS trunk section also had a more widespread silent-reading activation along the antero-posterior axis of the sulcus. Taken together, these findings suggest that STS anatomy can constitute a good indicator to locate or characterize functional activity. However, given the apparent complexity of the functional anatomy of voice areas (Belin et al. 2000; Belin et al. 2002; Pernet et al. 2015), a finer description of the STS anatomy is required for a better understanding of anatomo-functional correspondences inside these regions.

One potential relevant trait to characterize sulcal anatomy is depth. Indeed, depth fluctuations inside the STS can help to define potential landmarks to segment the sulcus (Auzias et al. 2015; Cykowski et al. 2008; Ochiai et al. 2004). Recent evidence shows that the STS, including its trunk section, contains a relatively invariant number of "sulcal pits", which are points of maximum depth within folds being very reproducible across subjects (Auzias et al. 2015; Im et al. 2010). Conversely, the STS would also contain an invariant number of "plis de passage" (PP), i.e., annectant gyri buried inside the fold that separate the sulcus into several parts (Ochiai et al. 2004), similar to the "Pli de passage fronto-parietal moyen" within the central sulcus (Boling et al. 1999). Each PP is thought to be more or less superficial across individuals and hemispheres, causing an important source of variability of both depth and visual external aspect of the sulcus. This variability constitutes the second reason why we should investigate STS depth. In addition to giving a fine description (and consequently a segmentation) of the sulcus, the variability of depth landmarks opens the way to the comparison between individuals, genders or hemispheres. A major finding demonstrating this is the STS depth asymmetry.

The right STS was found to be deeper than the left STS in a portion ventral to Heschl's gyrus, called the "STAP" (Superior Temporal Asymmetrical Pit, Leroy et al. 2015; Glasel et al. 2011). This asymmetry is highly significant and present irrespective of age, handedness and language lateralization. However, it is still not known if this anatomical trait is functionally relevant. A correspondence between sulcal depth and a functional area corresponding to the sensory-motor hand representation has been already found in the central sulcus (Boling et al. 1999), and observed qualitatively between voice areas and the STS (Pernet et al. 2015). Thus, and this is the third argument, variability of STS depth could be linked to functional variability in voice areas.

The purpose of the present study is to search for correspondences between functional activity elicited by voice perception and STS depth. To this end, we first constructed STS depth profiles, i.e., the depth fluctuations along the STS antero-posterior axis (Leroy et al. 2015), of 116 subjects from their cortical surface representation generated by the BrainVisa software (Mangin et al. 2004). Then, we projected individual functional maps from the voice localizer on these same corresponding cortical surface representations (Operto et al. 2008). This allowed us to generate individual functional profiles in the same coordinate space than depth profiles for better comparison. We examined anatomo-functional correspondence first qualitatively at the group level, by comparing functional profiles with depth profiles, then quantitatively at the individual level, by estimating the predictive power of the functional signal to infer the value of anatomical features, using a machine learning approach. We hypothesized that the depth within STS would provide landmarks indicating the location of voice-sensitive activity.

Materials and methods

Subjects

One-hundred and sixteen healthy subjects were scanned $(n = 116; 53 \text{ males}, 63 \text{ females}; \text{mean age } 23.7 \pm 5.8)$ as part of published and unpublished experiments of the Voice Neurocognition Laboratory (http://vnl.psy.gla.ac.uk/) of the Institute of Neuroscience and Psychology at University of Glasgow. Participants, drawn mostly from the Glasgow student population, were of various ethnic backgrounds, education and manual lateralization and all provided written informed consent prior to participation. The experiments were approved by the local ethics committee at University of Glasgow. Anatomical analysis was carried out on 95 subjects (51 males, 44 females; mean age 23.9 ± 6.1), whereas functional and anatomo-functional parts were performed on

74 subjects (34 males, 40 females; mean age 23.4 ± 4.9). Exclusion of subjects was due to algorithmic failure for depth or functional profile extraction (supplementary material figure C). All subjects kept for the study had both lower and upper functional profiles in addition to depth profiles.

MRI acquisition

All scans were acquired on a 3T Siemens (Erlangen, Germany) Tim Trio scanner at the Centre for Cognitive Neuroimaging (http://www.ccni.gla.ac.uk/), University of Glasgow.

High-resolution 3D T1-weighted sagittal scans were acquired for each subject (voxel size 1 mm^3 isotropic; acquisition matrix $256 \times 256 \times 192$).

Functional images were obtained from the voice localizer (Belin et al. 2000; Pernet et al. 2015) constituted of forty 8-s blocks of either vocal (20 blocks) or non-vocal (20 blocks) sounds. A single-shot gradient-echo echo-planar imaging (EPI) sequence was performed with the following parameters: field of view (FOV) = $210 \times 210 \text{ mm}^2$, 32 slices per volume, interleaved slices order, voxel size $3 \times 3 \times 3.3 \text{ mm}^3$, acquisition matrix 70×70 , flip angle = 77° , echo time (TE) = 30 ms, repetition time (TR) = 2 s, acquisition time (TA) = 2 s.

Anatomical analysis

Brainvisa pipeline

All anatomical images were post-processed at Neurospin center (Analysis and information processing unit UNATI, NeuroSpin, CEA Saclay, Gif-sur-Yvette) using the *Morphologist* pipeline in the BrainVisa software (Mangin et al. 2004). The pipeline includes the following steps: correction for spatial inhomogeneities in the T1w signal intensity, splitting of the hemispheres, tissue statistics estimation, white-gray matter classification and white matter reconstruction. As a result, an individual triangular mesh representation of the grey/white matter interface was obtained for both hemispheres of all subjects.

STS identification and drawing

The superior temporal sulcus (STS) is a highly distinguishable fold separating the superior from the middle temporal gyrus in the temporal lobe. It consists of extensive—both in width and length—areas of cortex buried in the upper and lower banks of the sulcus. The left and right STS fundi of each subject were drawn semi-automatically on the inner surface of the cortex (grey-white matter interface, Fig. 1a) using the SurfPaint module of the Anatomist visualization software (Le Troter et al. 2011). We first determined manually the anterior and posterior points of the sulcus based on anatomical landmarks easily identifiable in each subject. The anterior extremity was chosen as the tip of the temporal pole, posterior to polar temporal sulcus. In most cases, this sulcus was perpendicular to the STS and a clearly visible PP separates these two folds (Ochiai et al. 2004). The posterior extremity was chosen as the intersection of the main body of the sulcus with its posterior branches (that were not included).

Finally, the fundus of the STS was drawn automatically between the two extremities, following the deepest path between the two extremities (Le Troter et al. 2011). In short, we selected the "stem" of the STS (Bonte et al. 2013; Ochiai et al. 2004) which we call STS thereafter.

Depth profiles

For both hemispheres of each subject, sulcal depth was computed as the geodesic distance from the sulcal fundus to the outer cortex. More precisely, the algorithm selected the shortest path along the cortical surface from the deepest points of the STS to the gyral crowns (Rettmann et al. 2002). The depth was then sampled at 100 equally spaced locations along the antero-posterior axis of the STS fundus. As a result, two standardized individual depth profiles were extracted (left and right), where 0 represented the anterior extremity and 100 the posterior extremity of the STS fundus for each hemisphere, similar to the standardized depth curves used in Cykowski et al. (2008). An algorithmic failure during this depth profile extraction compelled us to keep only 95 subjects for next anatomical analysis (supplementary material figure C). Once extracted, depth profiles could be easily compared between subjects (Fig. 1a). An STS depth asymmetry index $AI = 2 \times (R - L)/(R + L)$, where R and L represent right and left depth, respectively, was computed for each individual at each STS coordinate. Positive AI values reflected a locally deeper right STS. Significant left-right differences were assessed using Mann-Whitney non-parametric tests across individuals, at each position of the STS axis. The resulting p values were corrected for multiple comparisons (Bonferroni).

Functional analysis

Voice localizer

Functional images were preprocessed in SPM8 (Wellcome Department of Cognitive Neurology, University College London). It included corrections for head motion, realignment of scans to the first volume, co-registration of the

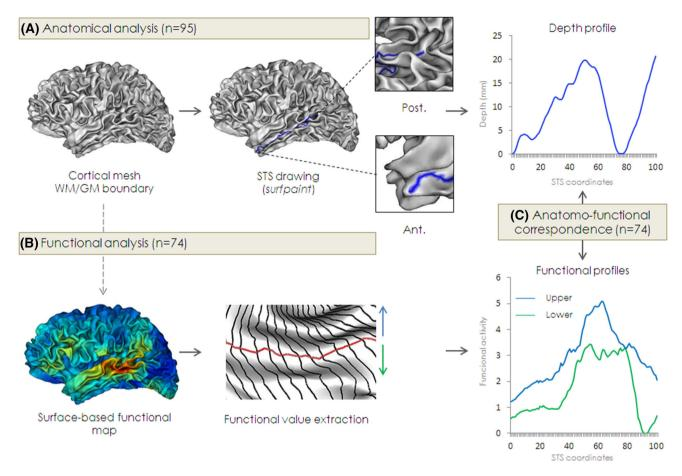

Fig. 1 Schematic description of the methods that were used in the paper. **a** The superior temporal sulcus (STS) was manually drawn on the cortical mesh of each subject. Depth values were computed and standardized on a common coordinate axis to build the depth profiles. **b** Functional voice > non-voice maps were individually projected on

mean EPI image to the corresponding individual anatomical scan and smoothing (Gaussian kernel of 8 mm full width at half maximum), as in Pernet et al. (2015).

We then performed first-level (single-subject) analysis using a design matrix that contained separate regressors for vocal and non-vocal sounds (Belin et al. 2000; Pernet et al. 2015), plus realignment parameters to account for residual motion artifacts. Two contrast maps: "Vocal > Non-Vocal" and "All sounds > Silence" were computed per subject.

Surface-based functional maps

Individual 3D functional maps were projected on the corresponding 2D cortical mesh representation (Fig. 1b) using the method presented in Operto et al. (2008), resulting in individual 2D surface-based functional maps.

Inter-subject cortical surface matching was performed using the Hip-Hop method (Auzias et al. 2013) available in the Cortical Surface toolbox in BrainVisa (https://mecabrain.org/software). We could then average functional

the cortical surface. Functional profiles were built by integrating functional activity from the upper and the lower banks of the STS at each coordinate of the STS previously drawn. \mathbf{c} Anatomo-functional correspondence was investigated by comparing the two types of profiles

maps across subjects to get a group-level overview of the voice areas localization on the cortex. The average map is represented in Fig. 3, upper row, on the HipHop138 group template (https://meca-brain.org/software/hiphop138/).

Individual maps were also overlapped with the corresponding STS lines to compute functional profiles as described in the next section.

Functional profiles

The surface-based functional map of each individual was used to generate a functional value for each of the 100 sections of the STS line. More precisely, at each coordinate of the STS fundus, functional values were integrated in the direction perpendicular to the STS fundus, across the upper and lower walls, within a distance of 25 mm. The HipHop process was used to compute the orthogonal direction to the sulcus. We showed a posteriori that this distance allowed integrating the highest level of functional activity (supplementary material figure B). This procedure resulted in upper and lower functional values at each STS coordinate and produced, for each hemisphere, an upper and lower functional profile, i.e., the functional activity located on the upper and lower walls of the sulcus, respectively, as shown in Fig. 1b, c. An algorithmic failure during this functional profile extraction compelled us to keep 74 subjects for which we had both lower and upper functional profiles in addition to depth profiles (supplementary material figure C).

These profiles give information about the functional fluctuations along the STS axis (Fig. 1c). In the end, each subject had four functional profiles: right upper (Rup) and lower (Rlow), and left upper (Lup) and lower (Llow). These functional profiles are defined in the same standardized STS axis than depth profiles, thus making them directly comparable.

Mann–Whitney non-parametric tests at each [0-100] coordinate were performed to investigate functional asymmetry, between hemispheres or between the two banks of the STS. Resultant *p* values were then corrected for multiple comparisons (Bonferroni).

Anatomo-functional analysis

The principal question of the present study was: can sulcal depth be a landmark of voice-sensitive functional activity? After characterizing the STS anatomy and functional activity, we therefore investigated anatomo-functional relations by comparing depth profiles with functional profiles (Fig. 1c). To this aim, we first examined if there was an anatomo-functional correspondence at the group level by qualitatively comparing fluctuations of depth and functional average profiles along the STS axis.

We then investigated the link between structure and function in a quantitative manner. We proceeded to a correlation analysis between depth and voice-related functional activity along the STS and across subjects. To limit the number of multiple comparisons and avoid an overly conservative Bonferroni correction, we restricted the spatial precision of this analysis. We divided each STS in ten equal sections, by averaging depth and functional values of ten consecutive coordinates into a single value. Correlation scores and corresponding p values were computed for all sections and for the four profiles: right and left upper and lower profiles (see Fig. 1c). We then performed a multiple testing correction (Bonferroni), considering significant scores with p < 0.05/10.

Finally, to further investigate the anatomo-functional correspondence at the individual level, we used a machine learning approach similar to the one used in (Weiner et al. 2014), based on supervised classification. According to the results obtained at the group-level (Fig. 3), we asked whether the functional activity estimated at a given point of

the STS could predict whether this point was located 'inside' or 'outside' the STAP. We used a simple logistic regression model f(X) = Y, with the input vector X of our model f defined as the concatenation of the values of the upper and lower profiles for the "Voice minus Nonvoice" contrast. To define the output Y of the model for each subject, we first located the individual deepest point of the STS within the STAP that had been defined at the group level (see Fig. 2); then, we defined the region centered on this point with the same width as the group STAP (inside: y = +1), and the points outside of this region were labeled with y = -1. The generalization performances of the model were assessed by measuring the balanced accuracy (Brodersen et al. 2010) in a tenfold cross-validation (i.e., where we left out one tenth of the subjects for the test set in each fold). Finally, the significance of these results was estimated by repeating this analysis using datasets where the labels y are randomly permuted (N = 10,000 times), which allowed computing the probability that the null hypothesis of no link between structure and function was valid.

Results

STS depth asymmetry

We found a strong asymmetry of the STS, with a deeper sulcus in the right hemisphere (Fig. 2). This trend was highly significant (Mann–Whitney, p < 0.001) between coordinates 49-93 on the STS axis, and was preserved after Bonferroni correction (Mann–Whitney, p < 0.05). We considered this region of significant asymmetry as the equivalent of the "STAP" (Superior Temporal Asymmetrical Pit) previously described by Leroy et al. (2015). This group-asymmetric segment approximately corresponds to the posterior half of the STS stem. If we consider the whole STS, with its posterior branches, it corresponds to the middle part of the sulcus. In the right hemisphere, the STAP corresponds to the deepest region of the sulcus, whereas in the left hemisphere it corresponds only to a local depth maximum because the deepest region is the intersection of the posterior ascending branches (the posterior extremity in Fig. 2).

At the individual level, we observed a large variability in depth profiles, due to distinct combinations of "plis de passage" (PP) for each subject. Nevertheless, 82% of our subjects (n = 78) showed a global rightward asymmetry, i.e., a positive average index of asymmetry (AI), with a mean AI of +15.4 ± 20%. When we computed the mean AI along the STS axis, we found a maximal value at coordinate 68 (Fig. 2), inside the STAP segment. A second asymmetry peak (AI = 12.7%, coordinate 18) was also Fig. 2 STS depth asymmetry. Group-average (\pm SEM) depth profiles of the right (in red) and left (in *blue*) STS, with depth values (mm) on the left vertical axis. The group-average index of asymmetry (AI %) is shown in black dotted line with values on the right vertical axis. Horizontal dotted line indicates null AI value. The most significant portion of right-left asymmetry (Mann-Whitney, p < 0.001) is represented by the orange overlay and illustrates the STAP (superior temporal asymmetrical pit, Leroy et al. 2015)

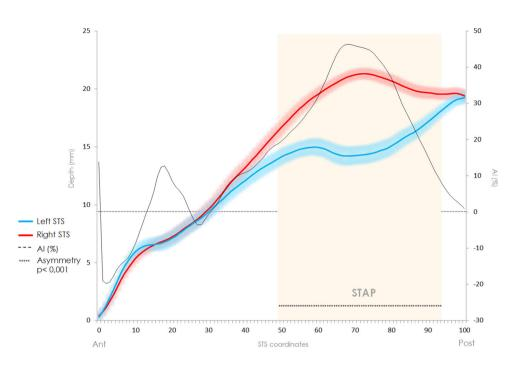

revealed in the anterior part of the sulcus, meaning that there is a trend in our population toward a deeper right STS in this region. The presence of a superficial PP was often observed on the left hemisphere in this part of the sulcus and could explain the peak of asymmetry.

Temporal voice areas (TVA)

As shown by average functional maps (Fig. 3, top), the contrast "Voice > Non-Voice" showed significant BOLD signal differences on both banks of the STS, as well as within the fold, which is the traditional location of the voice areas (Belin et al. 2000; Pernet et al. 2015). The contrast "All > Silence" (supplementary material figure A top row) revealed an activity localized around the upper bank of the STS and the primary auditory cortex.

These observations were found again on averaged functional profiles (Fig. 3, bottom row). They revealed a higher activity in the upper bank of the posterior STS bilaterally (p < 0.05, Bonferroni corrected) for the "Voice > Non-Voice contrast". For "All > Silence" contrast, functional activity is higher on the upper bank than on the lower bank (p < 0.05, Bonferroni corrected) and more extended along the STS axis bilaterally.

No significant difference between hemispheres was found at any location along the entire STS axis (p > 0.05Bonferroni corrected). Regarding the peaks of the groupaverage functional profiles, right voice activity was located at a larger coordinate than on the left side, particularly for the upper bank. Indeed, the functional peaks were, respectively, located at coordinates: Lup: 58, Llow: 55; Rup: 77, Rlow: 60 on the STS axis (Fig. 3).

Anatomo-functional correspondence

Our qualitative analysis of average profiles revealed a spatial correspondence between the deepest point of the STS inside the STAP region and the peak of voice activity, for both hemispheres (Fig. 3). More precisely, for both hemispheres and both upper and lower banks of the STS, the maximum of the average functional profile (Voice > Non-Voice) was very close to that of the average depth profile on our STS axis. Knowing that these depth peaks are not identically located in the two hemispheres (Left: 60; Right: 73), the functional peaks are also shifted as previously described (Lup: 58, Llow: 55; Rup: 77, Rlow: 60), suggesting that inter-hemispheric differences are similar for voice-specific functional activity and sulcal depth. To conclude, an anatomo-functional correspondence seems to exist inside the asymmetric region of the STS (STAP), human voice activity being focused into the deepest region of the sulcus. Note that this was not the case for the global auditory activity (All > Silence, supplementary material Figure A) where functional peaks are, respectively, at: Lup: 57, Llow: 44; Rup: 58, Rlow: 52 on the STS axis.

Quantitative analysis of the anatomo-functional correspondence is presented Fig. 4. Only one of the ten STS sections survived Bonferroni correction: the sixth section of the left inferior STS. This section corresponded to coordinates [50–59] on the STS axis and was located within the STAP. This is in agreement with previous groupwise qualitative results (Fig. 3). However, this linear correlation seems nevertheless weak, given that only one profile (Llow) showed significant scores after correction.

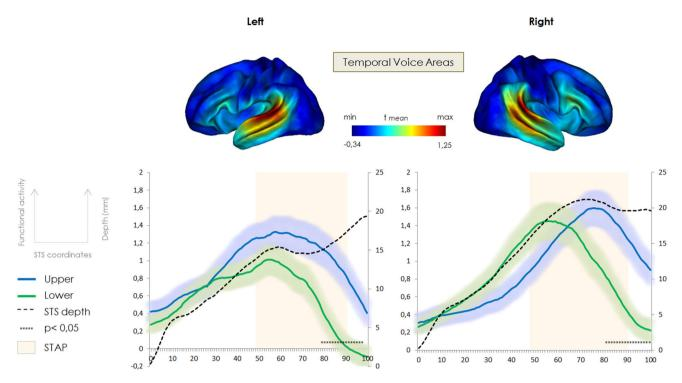

Fig. 3 Anatomo-functional correspondence in the STS. *Top panel* averaged surface-based functional maps of the voice areas projected on the HipHop138 template for the left (L) and right (R) hemisphere. The *color bar* indicates the mean t value of the functional activity. *Lower panel* anatomical (*black dotted line*) and functional (*blue line*)

for upper profile and *green line* for lower profile (\pm SEM) averaged profiles were represented together with the STAP region (*orange* overlay). The *stars line* indicates the significant upper–lower differences along the STS (Mann–Whitney, p < 0.05 Bonferroni corrected)

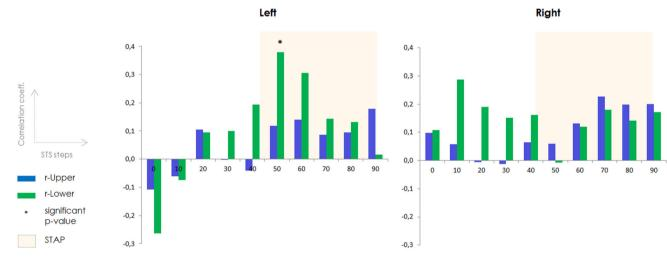

Fig. 4 Linear correlation (Pearson) between STS depth and functional activity along ten steps on the STS. The first coordinate of each step is indicated below the corresponding bar. *Bars* represent the correlation coefficients (r) obtained from the upper (*blue*) and lower

We hypothesize that this small effect was mainly due to the important inter-individual variability (see "Limitations and future work" section).

To investigate further anatomo-functional correspondences, we decided to explicitly test the link between high functional activity and STS depth at the individual

(green) banks of the STS in the right and left hemispheres. *Stars* represent steps with significant p values after Bonferroni correction (significant for Llow only)

level. Given the results observed qualitatively at the group-level (Fig. 3), we decided to focus this analysis on the particular region of the STAP, and explicitly test a relationship between functional activity and STAP localization.

At the individual level, the generalization performance of our machine learning model, i.e., the supervised classification of functional data into 'inside' or 'outside' the individual STAP, was of 61 and 71% (average balanced accuracies), respectively, in the left and right hemispheres, which is significantly different from chance level (50%) in both hemispheres (p < 0.0001). We can then examine the behavior of the model at the points of maximal activity, specifically by testing whether it predicts whether these points are located inside the STAP individually: the maximum of left (Linf) and right (Rinf) inferior profiles were located in the individual STAP in 56.8 and 73% of the subjects, respectively, whereas the maximum of left (Lsup) and right (Rsup) superior profiles were both located in the STAP in 100% of the subjects. These results, therefore, quantitatively demonstrate the anatomofunctional correspondence at the individual level.

Gender comparison

We performed additional analysis to examine whether previous findings were modulated by subject gender. There were no significant differences between the respective left and right STS depth profiles of males and females (Fig. 5). Both groups had a significant (p < 0.05, Bonferroni corrected) asymmetrical STAP region (between 51 and 90 for males, 55–90 for females).

Contrary to depth, functional profiles showed a trend towards an influence of gender. Indeed, Fig. 5 shows several portions of the STS where the functional profile of females differs from that of males (p < 0.05 uncorrected, plotted in blue for upper profiles, green for lower ones). These portions are more extended for upper profiles, and the differences always reflect higher activity in females than in males. These trends did not survive Bonferroni correction, however.

Noteworthy, the anatomo-functional correspondence between the deepest points of the STS and the peaks of voice activity found in the entire sample is clearly visible in each gender group. The average depth peaks inside the respective STAP regions were located at Left, 61; Right, 73 for females and Left, 55; Right, 76 for males. The average functional peaks were located at: Lup, 72; Llow, 54; Rup, 77; Rlow, 59 for females and Lup, 63; Llow, 57; Rup, 74, Rlow, 53 for males on the STS axis.

Discussion

The present study is the first to demonstrate a link between STS depth and functional activity in the temporal voice areas. We used an innovative method that first allowed us to finely characterize depth anatomy of the STS and to replicate the finding by Leroy et al. (2015) of a strong asymmetry in its middle part (the STAP, Fig. 2). Then, to

compare depth and functional profiles in a common referential and to highlight an anatomo-functional correspondence between the voice-sensitivity maxima and depth maxima inside the STAP region of the STS (Fig. 3). Finally, we demonstrated that this correspondence was present irrespective of hemisphere side and subject gender (Fig. 5) and could be found at the individual level too.

STS depth characterization

We found that the STS is highly asymmetric (p < 0.001) in most of our subjects (82%) with a deeper right STS in a middle portion of the sulcus (Fig. 2). This landmark seems to correspond to the STAP initially described in Leroy et al. (2015) and fits with previous reports of a rightward STS asymmetry (Bonte et al. 2013; Leroy et al. 2015; Li et al. 2014; Van Essen 2005; Im et al. 2010; Ochiai et al. 2004). As in previous investigations (Leroy et al. 2015; Bonte et al. 2013), the STAP found here represented a large part of the STS trunk section, with a right peak deeper than 20 mm, and was present irrespective of the gender.

The method used here for the STS exploits the 'depth profiles' representation previously validated on the central sulcus (CS) (Cykowski et al. 2008; Hopkins et al. 2014). However, instead of extracting automatically the sulcus as 3D object, as done in anatomical studies of the CS (Cykowski et al. 2008; Hopkins et al. 2014; Sastre-Janer et al. 1998) and the STS (Glasel et al. 2011; Leroy et al. 2015; Ochiai et al. 2004), we performed a semi-automatic drawing of each individual sulcus. This approach presents several advantages: first, the semi-automatic drawing avoids possible misidentification of sulci: merging can occur between the STS and adjacent sulci, disrupting automatic sulcal identification. Second, defining the anterior and posterior extremities of the STS trunk in a consistent manner is extremely difficult automatically, which is why we favored a manual selection. Third, the two-dimensional sulcal line constructed by our method can go through sulcal interruptions over the PPs, resulting in a single connected line, while automatic representations are segmented in several pieces (Ochiai et al. 2004). Finally and crucially, functional activity can be more easily projected on this 2D sulcal line and analyzed in the same referential.

Because of these advantages and given the fact that our results are in line with those of previous studies, we argue that the semi-automatic method is well adapted to study anatomo-functional correspondence.

Anatomo-functional correspondence between STS pit and voice-sensitivity maxima

The first question in this study sought to determine if STS depth could be related to voice-sensitive functional

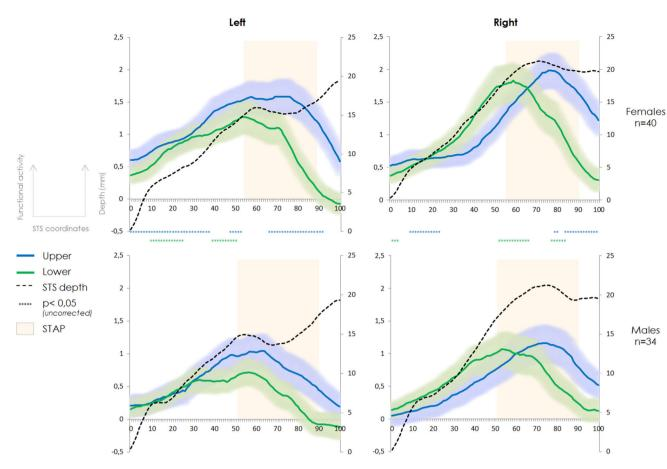

Fig. 5 Effect of gender on STS asymmetry and function. Anatomical (black dotted line) and functional averaged profiles (blue line for upper profile and green line for lower profile (\pm SEM) were represented together with the STAP region (orange overlay) for females (top panel) and males (lower panel). The blue stars line

activity, and potentially provide landmarks of this activity. Several reports have shown that the functional activity elicited by human voice perception peaks in the middle region of the STS (Belin et al. 2000; Deen et al. 2015; Kreifelts et al. 2009) or, similarly, at the level of the middle cluster of TVAs (Pernet et al. 2015). However, for the first time, we highlighted a more accurate localization of this functional peak based on anatomical landmarks. We found a bilateral spatial correspondence between the STS depth peak inside the STAP region and the functional peak of voice-sensitive activity (Fig. 3). By looking at surfacebased functional maps and considering the location of the STAP (Leroy et al. 2015), we can see that this spatial correspondence occurs, on the length axis, at a middle section of the entire sulcus corresponding to the 'posterior sulcal root' (Ochiai et al. 2004) ventral to the planum temporale. To localize this correspondence on the depth axis, we integrated repeatedly the voice-related activity within an increasingly large distance from the STS fundus. Results showed that the peaks were located on the top of

indicates the significant gender differences along the STS for upper profiles, whereas the *green stars line* indicates the significant gender differences along the STS for lower profiles (Mann–Whitney, p < 0.05 uncorrected)

right STS banks, around 20 mm from the sulcal fundus. However, on the left hemisphere, the peaks were located beyond the upper bank but also in the fundus of the STS (supplementary material figure B, maps Fig. 3). Hence, the depth peaks of the STS within the STAP constitute landmarks that indicate the position of voice functional peaks along the STS length axis. This landmark has the same localization value than the 'hand-knob' or the 'Pli-depassage fronto-parietal moyen' used to localize the primary hand motor area along the length of the central sulcus (Yousry et al. 1997; Boling et al. 1999).

The anatomo-functional correspondence was found in both hemispheres and both sulcal banks, but functional differences could be noticed between these cortical regions. On one hand, we did not find significant differences in functional activity between the two hemispheres (p > 0.05Bonferroni corrected), but found a trend towards a higher activity on the right side, confirming previous results (Belin et al. 2000; Pernet et al. 2015). On the other hand, we found that activity was higher in the upper bank of the STS (Fig. 3) compared to the lower bank. This could be explained by a greater recruitment of the STG rather than MTG during voice perception (Belin et al. 2000; Deen et al. 2015; Pernet et al. 2015). Only differences in the posterior part of the STS survived statistical corrections, meaning that in this region the upper bank of the STS (STG) is much more recruited than the lower bank (MTG). This trend could be driven by the vertical orientation of the posterior sylvian fissure: the activity would follow the STG rather than ventral regions, which seem more implicated in face perception (Deen et al. 2015; Pelphrey et al. 2005).

Another important finding was that the anatomo-functional correspondence was found in both genders (Fig. 5). However, one unanticipated result was that females exhibited higher voice activity than males in several portions of the STS (p > 0.05 uncorrected). Only one study (Arhens et al. 2014) describes a gender effect in temporal voice areas using multivariate pattern analysis. They showed a better vocal/non-vocal classification in females than in males in the middle parts of bilateral MTG and the right STG. Here, this trend could be related to the fact that we found gender differences between both lower profiles and upper profiles along the STS axis. This raises interesting questions regarding the possible influence of anatomy on this different functional sensitivity to voice between genders.

Finally, we demonstrated that the anatomo-functional correspondence exists at the individual level. Indeed, machine learning techniques were able to individually predict the depth-relative position of an STS point based on functional information. For the majority of subjects, the maximal functional peak was located inside their individual STAP. Crucially, this correspondence was found in all subjects if we take into account the upper bank of the STS. This finding, while preliminary, supports the idea of an STS depth landmark for voice-sensitive activity previously suggested by the qualitative results (Fig. 3). Nonetheless, there are still many unanswered questions about the link between depth and function.

What link between STS depth and voice-related activity?

The anatomo-functional correspondence found here does not allow us to infer if depth and voice-sensitive activity are causally linked. However, several points can be addressed because they could directly or indirectly link these two features, for example during development.

On one hand, we know from previous studies that voice perception is already functional in infants and even in neonates (Kisilevsky et al. 2003; Ockleford et al. 1988) and that a voice-sensitive cortex is already present in 3-monthold infants (Blasi et al. 2011; Grossmann et al. 2010). On the other hand, anatomical studies showed that a deeper right STS is already observable in fetuses (Kasprian et al. 2011) and persists throughout the human lifespan (Bonte et al. 2013; Glasel et al. 2011; Leroy et al. 2015). Taken together, these reports suggest that the establishment of the depth asymmetry of the STS and its sensitization to human voice occur very early during the prenatal life, and that the cortex in this region becomes really selective to voice perception during infancy.

A key region in a deep sulcus

The fact that the most voice-sensitive region is located at the level of an asymmetrical and deep part of the sulcus might be more than mere coincidence. Indeed this STS region, as a sulcal pit, is supposed to gather several key features that would make it particularly interesting.

First of all, sulcal pits have been shown to be highly heritable and reproducible across subjects, with a more pronounced effect in deeper sulci (Auzias et al. 2015; Im et al. 2010; Lohmann et al. 1999). Obviously, this cannot be segregated from the hierarchical emergence of folds during development (Chi et al. 1977; Lohmann et al. 1999). The STS has been shown to be a primary fold appearing early in the development (Chi et al. 1977; Dubois et al. 2008) with a rapid growth of depth during the first years of life (Meng et al. 2014). Crucially, its asymmetry is already present in utero and persist until adulthood (Glasel et al. 2011; Kasprian et al. 2011; Leroy et al. 2015). The importance of these results is twofold: first, the most voicesensitive cortex is located in a region that is stable both inter- and intra-individually. Second, the depth of this region is still evolving during the first years of life, a period which is crucial for vocal social interactions. Conversely, voice perception is early developed in humans (Kisilevsky et al. 2003; Ockleford et al. 1988), and is a primitive ability shared with others species including its cerebral substrate (Andics et al. 2014; Petkov et al. 2008; Sadagopan et al. 2015). Thus, it can be proposed that the location of the voice activity is in good agreement by the stable and primitive nature of the depth pit.

Another feature that can play a role in the anatomofunctional correspondence observed in this paper is the structural connectivity. In the key study of Leroy et al. (2015), the authors revealed an effect of callosal connectivity on the STS asymmetry, and suggested that the white matter fibers may constrain the folding anatomy. However, given that the asymmetry was reduced but not absent in corpus callosum agenesis and according to new hypothesis on gyrification (Ronan and Fletcher 2015; Xu et al. 2010), we cannot assert that the sulcal pit within the STAP region is only impacted by structural connectivity. Rather, we can hypothesize that white fibers may be a factor among others that influence the depth of the STS during first years of life (Meng et al. 2014), and that this influence would be heterogeneous along the STS like sensitivity for voice is heterogeneous.

Finally, the voice-sensitive region described in this study could be located in a functional strategic place. At the whole brain scale, STS appears as a hub region for both social perception (Allison et al. 2000; Lahnkoski et al. 2012) and language, between the ventral and the dorsal streams (Hickok and Poeppel 2007). At a smaller scale, the sulcal pit of interest here is located functionally near the primary auditory cortex on Heschl's gyrus, and anatomically close to the intermediate PP (Ochiai et al. 2004). This sulcal interruption was previously described as asymmetric, with a PP much more superficial in the left STS compared to the right (Ochiai et al. 2004). Nevertheless, the functional significance of these sulcal bridges is interesting and needs to be further explored, in line with the observation that three main PP are crossing the STS similar to the three voice patches described along this sulcus (Pernet et al. 2015).

Limitations and future work

The main limitation of this study concerns the individual variability that made the anatomo-functional correspondence more arduous to detect. We encountered two sources of variability in this study: the first one was anatomical and concerns essentially the presence of PP inside the sulcus that exhibit variable levels of depth (Ochiai et al. 2004; Leroy et al. 2015) depending on the subject and the hemisphere. These PP can strongly modify the aspect of two individual depth profiles and make the detection of the depth pit harder. The second source of individual variability was functional and derives from the considerable spatial variability of voice-sensitive peaks (Pernet et al. 2015). Individual functional profiles revealed several voice peaks along the STS and the highest one was not necessarily the one observed at the group level (Fig. 3). These two sources of variability could explain the weakness of the correlation analysis (Fig. 4), despite the existence of a relationship between voice-sensitive functional activity and STAP, as demonstrated by our classification approach.

Another limitation of this study comes from the removal of part of the subjects (see supplementary material, Figure C). Solving the occasional algorithmic failures that led to excluding subjects would certainly improve our statistical analysis.

Other improvements could be made for future investigations. First, it might be possible to use other landmarks on the STS in addition to the extremities (see Fig. 2). This could improve the alignment of both depth and functional profiles between subjects. For example, a strategy would be to label stable gyri around the STS (as in Glasel et al. 2011; Leroy et al. 2015), or the PP, whose number has been shown to be constant across individuals despite variable depth levels (Ochiai et al. 2004). Along the same line, other sulcal features than depth could be studied, such as variable morphological traits that could be linked to functional variability, as done by Sun et al. (2015). In this work, the authors characterized both anatomical and functional individual variability and found correspondences based on correlation analysis.

Acknowledgements We gratefully acknowledge the support of Grant AJE201214 by the Fondation pour la Recherche Médicale (France) to P.B, and of Labex BLRI (Aix-Marseille Universitié, France) to CB. Research supported by Grants ANR-16-CONV-0002 (ILCB), ANR-11-LABX-0036 (BLRI) and ANR-11-IDEX-0001-02 (A*MIDEX).

References

- Allison T, Puce A, McCarthy G (2000) Social perception from visual cues: role of the STS region. Trends Cogn Sci 7(4):267–278
- Andics A, Gacsi M, Farago T, Kis A, Miklosi A (2014) Voicesensitive regions in the dog and human brain are revealed by comparative fMRI. Curr Biol 24(5):574–578
- Arhens M-M, Hasan BAS, Giordano B, Belin P (2014) Gender differences in the temporal voice areas. Front Neurosci 8:228
- Auzias G, Lefevre J, Le Troter A, Fischer C, Perrot M, Régis J, Coulon O (2013) Model-driven harmonic parameterization of the cortical surface: HIP-HOP. IEEE Trans Med Imaging 32(5):873–887
- Auzias G, Brun L, Deruelle C, Coulon O (2015) Deep sulcal landmarks: algorithmic and conceptual improvements in the definition and extraction of sulcal pits. NeuroImage 111:12–25. doi:10.1016/j.neuroimage.2015.02.008
- Belin P, Zatorre RJ, Lafaille P, Ahad P, Pike B (2000) Voice-selective areas in human auditory cortex. Nature 403(20):309–312
- Belin P, Zatorre RJ, Ahad P (2002) Human temporal-lobe response to vocal sounds. Cogn Brain Res 13:17–26
- Blasi A, Mercure E, Lloyd-Fox S, Thomson A, Brammer M, Sauter D, Deeley Q et al (2011) Early specialization for voice and emotion processing in the infant brain. Curr Biol 21(14):1220–1224. doi:10.1016/j.cub.2011.06.009
- Boling W, Olivier A, Bittar RG, Reutens D (1999) Localization of hand motor activation in Broca's Pli de Passage Moyen. J Neurosurg 91(6):903–910
- Bonte M, Frost MA, Rutten S, Ley A, Formisano E, Goebel R (2013) Development from childhood to adulthood increases morphological and functional inter-individual variability in the right superior temporal cortex. Neuroimage 83:739–750
- Brodersen KH, Ong CS, Stephan KE, Buhmann JM (2010) The balanced accuracy and its posterior distribution. In: 2010 20th international conference on pattern recognition (ICPR). IEEE, pp 3121–3124
- Charest I, Pernet C, Latinus M, Crabbe F, Belin P (2013) Cerebral processing of voice gender studied using a continuous carryover FMRI design. Cereb Cortex 23(4):958–966
- Chi JG, Dooling EC, Gilles FH (1977) Gyral development of the human brain. Ann Neurol 1(1):86–93. doi:10.1002/ana. 410010109
- Cykowski MD, Coulon O, Kochunov PV, Amunts K, Lancaster JL, Laird AR, Glahn DC, Fox PT (2008) The central sulcus: an observer-independent characterization of sulcal landmarks and depth asymmetry. Cereb Cortex 18(9):1999–2009

- Deen B, Koldewyn K, Kanwisher N, Saxe R (2015) Functional organization of social perception and cognition in the superior temporal sulcus. Cereb Cortex 25(11):4596–4609. doi:10.1093/ cercor/bhv111
- Dubois J, Benders M, Cachia A, Lazeyras F, Ha-Vinh Leuchter R, Sizonenko SV, Borradori-Tolsa C, Mangin JF, Hüppi PS (2008) Mapping the early cortical folding process in the preterm newborn brain. Cereb Cortex 18(6):1444–1454. doi:10.1093/cercor/bhm180
- Ethofer T, Bretscher J, Gschwind M, Kreifelts B, Wildgruber D, Vuilleumier P (2012) Emotional voice areas: anatomic location, functional properties, and structural connections revealed by combined fMRI/DTI. Cereb Cortex 22(1):191–200. doi:10.1093/ cercor/bhr113
- Glasel H, Leroy F, Dubois J, Hertz-Pannier L, Mangin JF, Dehaene-Lambertz G (2011) A robust cerebral asymmetry in the infant brain: the rightward superior temporal sulcus. Neuroimage 3(58):716–723
- Grossmann T, Oberecker R, Koch SP, Friederici AD (2010) The developmental origins of voice processing in the human brain. Neuron 65(6):852–858. doi:10.1016/j.neuron.2010.03.001
- Hickok G, Poeppel D (2007) The cortical organization of speech processing. Nat Rev Neurosci 8(5):393–402. doi:10.1038/ nrn2113
- Hopkins WD, Meguerditchian A, Coulon O, Bogard SL, Mangin JF, Sherwood CC, Grabowki MW et al (2014) Evolution of the central sulcus morphology in primates. Brain Behav Evol 84:19–30
- Im K, Jo HJ, Mangin J-F, Evans AC, Kim SI, Lee J-M (2010) Spatial distribution of deep sulcal landmarks and hemispherical asymmetry on the cortical surface. Cereb Cortex 20(3):602–611. doi:10.1093/cercor/bhp127
- Kasprian G, Langs G, Brugger PC, Bittner M, W M, Arantes M, Prayer D (2011) The prenatal origin of hemispheric asymmetry: an in utero neuroimaging study. Cereb Cortex 21(5):1076–1083. doi:10.1093/cercor/bhq179
- Kisilevsky BS, Hains SMJ, Lee K, Xie X, Huang H, Ye HH, Zhang K, Wang Zengping (2003) Effects of experience on fetal voice recognition. Psychol Sci 14(3):220–224
- Kreifelts B, Ethofer T, Shiozawa T, Grodd W, Wildgruber D (2009) Cerebral representation of non-verbal emotional perception: fMRI reveals audiovisual integration area between voice- and face-sensitive regions in the superior temporal sulcus. Neuropsychologia 47(14):3059–3066. doi:10.1016/j.neuropsycholo gia.2009.07.001
- Lahnkoski JM, Glerean E, Salmi J, Jaaskelainen LP, Sams M, Hari R, Nummenmaa L (2012) Naturalistic fMRI mapping reveals superior temporal sulcus as the hub for the distributed brain network for social perception. Front Hum Neurosci 6(233). http://www.ncbi.nlm.nih.gov/pmc/articles/PMC3417167/
- Latinus M, McAleer P, Bestelmeyer PEG, Belin P (2013) Norm-based coding of voice identity in human auditory cortex. Curr Biol 23(12):1075–1080
- Le Troter A, Rivière D, Coulon O (2011) An interactive sulcal fundi editor in BrainVisa. In: 17th international conference on human brain mapping. Organization for Human Brain Mapping
- Leroy F, Cai Q, Bogart SL, Dubois J, Coulon O, Monzalvo K, Fischer C et al (2015) New human-specific brain landmark: the depth asymmetry of superior temporal sulcus. Proc Natl Acad Sci 112(4):1208–1213. doi:10.1073/pnas.1412389112
- Li G, Nie J, Wang L, Shi F, Lyall AE, Lin W, Gilmore JH, Shen D (2014) Mapping longitudinal hemispheric structural asymmetries of the human cerebral cortex from birth to 2 years of age. Cereb Cortex 24(5):1289–1300. doi:10.1093/cercor/bhs413
- Lohmann G, Von Cramon DY, Steinmetz H (1999) Sulcal variability of twins. Cereb Cortex 9(7):754–763. doi:10.1093/cercor/9.7. 754

- Mangin JF, Rivière D, Cachia A, Duchesnay E, Cointepas Y, Papadopoulos-Orfanos D, Collins DL, Evans AC, Régis J (2004) Object-based morphometry of the cerebral cortex. IEEE Trans Med Imaging 23(8):968–982. doi:10.1109/TMI.2004.831204
- Meng Y, Li G, Lin W, Gilmore JH, Shen D (2014) Spatial distribution and longitudinal development of deep cortical sulcal landmarks in infants. NeuroImage 100(October):206–218. doi:10.1016/j. neuroimage.2014.06.004
- Ochiai T, Grimault S, Scarvada D, Roch G, Hori T, Rivière D, Mangin J-F, Regis J (2004) Sulcal pattern and morphology of the superior temporal sulcus. Neuroimage 2(22):706–719
- Ockleford EM, Vince MA, Layton C, Reader MR (1988) Responses of neonates to parents' and others' voices. Early Hum Dev 18(1):27–36
- Operto G, Bulot R, Anton J-L, Coulon O (2008) Projection of fMRI data onto the cortical surface using anatomically-informed convolution kernels. NeuroImage 39(1):127–135. doi:10.1016/j. neuroimage.2007.08.039
- Pelphrey KA, Morris JP, Michelich CR, Allison T, McCarthy G (2005) Functional anatomy of biological motion perception in posterior temporal cortex: an fMRI study of eye, mouth and hand movements. Cereb Cortex 15(12):1866–1876. doi:10.1093/ cercor/bhi064
- Pernet CR, McAleer P, Latinus M, Gorgolewski KJ, Charest Ian, Bestelmeyer PEG, Watson RH et al (2015) The human voice areas: spatial organization and inter-individual variability in temporal and extra-temporal cortices. NeuroImage 119:164–174. doi:10.1016/j.neuroimage.2015.06.050
- Petkov CI, Kayser C, Steudel T, Whittingstall K, Augath M, Logothetis NK (2008) A voice region in the monkey brain. Nat Neurosci 11:367–374
- Rettmann ME, Han X, Chenyang X, Prince JL (2002) Automated sulcal segmentation using watersheds on the cortical surface. NeuroImage 15(2):329–344. doi:10.1006/nimg.2001.0975
- Ronan L, Fletcher PC (2015) From genes to folds: a review of cortical gyrification theory. Brain Struct Funct 220(5):2475–2483. doi:10.1007/s00429-014-0961-z
- Sadagopan S, Temiz-Karayol NZ, Voss HU (2015) High-field functional magnetic resonance imaging of vocalization processing in marmosets. Sci Rep 5(June):10950. doi:10.1038/ srep10950
- Sastre-Janer FA, Regis J, Belin P, Mangin JF, Dormont D, Masure MC, Remy P, Frouin V, Samson Y (1998) Three-dimensional reconstruction of the human central sulcus reveals a morphological correlate of the hand area. Cereb Cortex 8(7):641–647
- Sun ZY, Pinel P, Rivière D, Moreno A, Dehaene S, Mangin J-F (2015) Linking morphological and functional variability in hand movement and silent reading. Brain Struct Funct. doi:10.1007/ s00429-015-1106-8
- Van Essen DC (2005) A population-average, landmark- and surfacebased (PALS) atlas of human cerebral cortex. NeuroImage 28(3):635–662. doi:10.1016/j.neuroimage.2005.06.058
- Weiner KS, Golarai G, Caspers J, Chuapoco MR, Mohlberg H, Zilles K, Amunts K, Grill-Spector K (2014) The mid-fusiform sulcus: a landmark identifying both cytoarchitectonic and functional divisions of human ventral temporal cortex. Neuroimage 84:453–465
- Xu G, Knutsen AK, Dikranian K, Kroenke CD, Bayly PV, Taber LA (2010) Axons pull on the brain, but tension does not drive cortical folding. J Biomech Eng 132(7):71013. doi:10.1115/1. 4001683
- Yousry TA, Schmid UD, Alkadhi H, Schmidt D, Peraud A, Buettner A, Winkler P (1997) Localization of the motor hand area to a knob on the precentral gyrus. A new landmark. Brain 120(1):141–157