



Case Report: *Vibrio cholerae* Biliary Tract Infections in Two North Africans in France

Philippe Parola, Hussein Anani, Carole Eldin, Gregory Dubourg, Jean-Christophe J.-C. Lagier, Anthony Levasseur, Jean-Paul Casalta, Didier Raoult, Pierre-Edouard Fournier

► To cite this version:

Philippe Parola, Hussein Anani, Carole Eldin, Gregory Dubourg, Jean-Christophe J.-C. Lagier, et al.. Case Report: *Vibrio cholerae* Biliary Tract Infections in Two North Africans in France. American Journal of Tropical Medicine and Hygiene, 2020, 102 (6), pp.1306 - 1308. 10.4269/ajtmh.19-0884 . hal-02525184

HAL Id: hal-02525184

<https://amu.hal.science/hal-02525184>

Submitted on 9 Mar 2021

HAL is a multi-disciplinary open access archive for the deposit and dissemination of scientific research documents, whether they are published or not. The documents may come from teaching and research institutions in France or abroad, or from public or private research centers.

L'archive ouverte pluridisciplinaire **HAL**, est destinée au dépôt et à la diffusion de documents scientifiques de niveau recherche, publiés ou non, émanant des établissements d'enseignement et de recherche français ou étrangers, des laboratoires publics ou privés.

Case Report: *Vibrio cholerae* Biliary Tract Infections in Two North Africans in France

Philippe Parola,^{1,2*} Hussein Anani,^{1,2} Carole Eldin,^{1,2} Gregory Dubourg,^{2,3} Jean-Christophe Lagier,^{2,3} Anthony Levasseur,^{2,3} Jean-Paul Casalta,² Didier Raoult,^{2,3} and Pierre-Edouard Fournier^{1,2}

¹Aix Marseille Univ, IRD, AP-HM, SSA, VITROME, Marseille, France; ²IHU-Méditerranée Infection, Marseille, France; ³Aix Marseille Univ, IRD, AP-HM, MEPHI, Marseille, France

Abstract. The origin of a cholera outbreak may be unclear, as recently in Algeria. In two patients from North Africa, *Vibrio cholerae* was isolated in the context of hepatobiliary tract infections without any known outbreak. Gallbladder and asymptomatic long-term carriers might play a role in the emergence of cholera.

Cholera is an acute, watery diarrheal illness caused by the bacterium *Vibrio cholerae*. It remains a public health issue in many parts of the world, with millions of cases and around 100,000 deaths annually.¹ The environmental niches of *V. cholerae* include saline coastal waters, rivers, and estuaries, often in association with crustacean zooplankton. Thus far, 210 serogroups of *V. cholerae* have been described, among which those secreting the cholera toxin can cause outbreaks. *Vibrio cholerae* serogroup O1 biotype El Tor is the cause of the current pandemic that has been ongoing since the 1960s.¹ Major outbreaks are currently ongoing, mainly in sub-Saharan Africa and in Hispaniola.¹ Serotype O139, which emerged in the 1990s and spanned most of Asia, is now rarely isolated.¹

In August 2018, the Algerian health authorities disclosed a cholera outbreak in the northern part of Algeria, almost 40 years after the last epidemic in the country.² In early September 2018, more than 200 patients with cholera-like symptoms had been hospitalized, leading to two deaths. Cases were reported in seven wilayas (provinces), and *V. cholerae* was identified in the city of Blida, in the Bani Azza river that extends to the beach in the Algiers area. *Vibrio cholerae* O1 biotype El Tor serotype Ogawa was confirmed in 83 cases at the Pasteur Institute in Algiers.²

The most recent information suggests that the outbreak is now over.¹ However, the origin of the emergence of this epidemic is unclear. Recent genomic works suggest that, apparently, epidemic clones do not implant themselves in endemic form outside Asian foci.¹ Human movement from Asia would have the greatest impact for the spread and persistence of *V. cholerae*, rather than the reemergence of a local lineage of *V. cholerae*.¹ We report here two cases from Algeria and Tunisia, in which *V. cholerae* was isolated in the absence of any watery diarrheal symptoms or any known cluster or outbreak of cholera.

CASE REPORTS

Case 1: A 21-year-old woman with no specific medical history underwent a cholecystectomy under laparoscopy in June 2017 in Oran, Algeria, as the result of biliary colic. A T-shaped tube was inserted intraoperatively to deal with biliary leak following the cholecystectomy. Analysis of the gall bladder revealed signs of chronic cholecystitis. Forty-eight hours after surgery, she became icteric with abdominal pain. Another surgical procedure found a postoperative complication with a laceration in the common bile duct and the common hepatic duct which

extended to the convergence. This laceration was responsible for a chronic biliary peritoneal effusion, icterus (total bilirubinaemia: 45 µmol/L), and hepatic cytolysis (aspartate transaminase: 217 UI/L and Alanine transaminase: 283 UI/L). She was operated upon in September 2017 in Marseille, France, to repair the common bile duct and was transferred to a ward with Jackson–Pratt drains. Forty-eight hours after this surgery, she became febrile. Biliary fluids were collected from the drains and sent for microbiological analysis. After 24 hours, *V. cholerae* was identified in the culture (strain G 1596). One sample also yielded the presence of *Morganella morganii*. The patient was treated with doxycycline and ciprofloxacin for 15 days and remained healthy. No family member living with the patient carried any *Vibrio*.

Case 2: A 69-year-old Tunisian patient who has been living in France for 30 years, and who made frequent trips to his native country every year, was hospitalized in July 2018 near Marseille, France. His medical history included gastric adenocarcinoma in 2012, which was treated with gastrectomy and chemotherapy, with a final check in 2016, and a cholecystectomy. He presented on July 12, 2018 with epigastric pain, transient diarrhea, and no fever. The blood bioassay showed elevated liver transaminases, cholestasis (aspartate transaminase 121 UI/L, alanine transaminase 142 UI/L, alkaline phosphatase 479 UI/L, gamma-glutamyl transferase 424 UI/L), hyperbilirubinaemia (26 µmol/L), and polymorphonuclear leukocytosis (11 Giga/L). A gastric endoscopy was normal. He received empirical treatment through amoxiclav plus ciprofloxacin. When three blood cultures collected on July 19, 2018 isolated *V. cholerae* (strain P8118), he received empirical treatment with ceftriaxone and doxycycline and was referred to our center. No fever or diarrhea was observed. A computerized tomography (CT) scan on July 26, 2018 showed hypotonia of the intrahepatic bile ducts and the main bile duct, with enhancement of the wall of the common bile duct, evoking cholecystitis, multiple and bi-lobar hypodense and hypo-elevated intrahepatic formations, with an enhanced appearance at the portal wall, suggesting abscess. Stool cultures performed during the antibiotic treatment remained negative. He recovered in 1 week.

GENOME SEQUENCING

The genomes of the strains of both patients were sequenced using a MiSeq sequencer and the mate pair strategy (Illumina, San Diego, CA). The Algerian strain G1596 exhibited a 4,082,004-bp-long genome made of 193 contigs. The genome of the Tunisian strain P8118 was 3,692,732-bp long and was made of 1,253 contigs. Based on core genome analysis, these two strains were clustered in a *V. cholerae* group named pandemic sister group³ (Figure 1). Members of this group have previously been

*Address correspondence to Philippe Parola, VITROME, Institut Hospitalo-Universitaire Méditerranée Infection, 19-21 Blvd. Jean Moulin, Marseille 13005, France. E-mail: philippe.parola@univ-amu.fr

cholera with watery diarrhea associated with acute acalculous cholecystitis was reported in 1995 with *V. cholerae* O1 El Tor isolated in the fluid, and a “milky” sediment was found within the gallbladder after cholecystectomy.⁷ In 1996, a patient from Bolivia developed symptoms of acute cholecystitis and his bile culture grew *V. cholerae* O1 El tor.⁸ In addition, non-O1 strains have been isolated from patients with several infections and from the gallbladder,^{9–11} as reported in our patient from Algeria.

Here, it was found that strains P8118 and G1596, both harboring virulence genes that suggest their pathogenic potential, are related to pandemic *V. cholerae* strains, which may constitute a reservoir of cholera outbreak in North Africa. However, the existence of such carriers and their role in the recurrence and transmission of cholera deserve further investigation. Another issue is that *V. cholerae* cholera agents are reputed to be non-invasive, with bacteremia being an apparently rare event. Three blood cultures were however positive in our Tunisian patient. Interestingly, the first case of a septicemia due to *V. cholerae* O139

terestingly, the first case of a septicemia due to *V. cholerae* O139



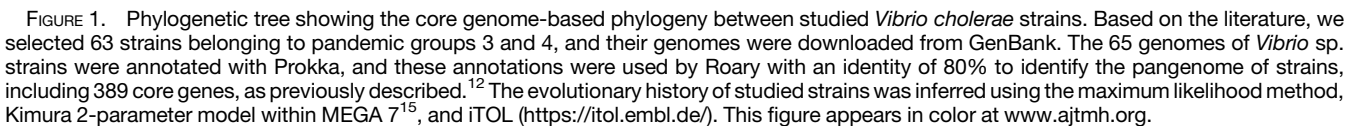

was reported in an adult patient in South India with chronic liver disease.¹² Fewer than 10 cases of *V. cholerae* O1 bacteremia have been reported, including cases postdating a related outbreak and presenting with unusual features or complications.^{13,14}

In addition to the spread of cholera through human movement, the role of asymptomatic long-term carriers and the role of gallbladder might be underestimated in the emergence of the disease.

Received December 2, 2019. Accepted for publication February 16, 2020.

Published online March 23, 2020.

Financial support: This study was supported by the Institut Hospitalo-Universitaire (IHU) Méditerranée Infection, the National Research Agency under the program « Investissements d'avenir », reference ANR-10-IAHU-03, the Région Provence Alpes Côte d'Azur, and European funding FEDER PRIMI.

Authors' addresses: Philippe Parola and Carole Eldin, Aix Marseille Univ, IRD, AP-HM, SSA, VITROME, Marseille, France, and IHU-Méditerranée Infection, Marseille, France, E-mails: philippe.parola@univ-amu.fr and pierre-edouard.fournier@univ-amu.fr. Hussein Anani, Aix Marseille Univ, IRD, AP-HM, SSA, VITROME, Marseille, France, E-mail: husseinanani2289@hotmail.com. Gregory Dubourg, Jean-Christophe Lagier, Anthony Levasseur, and Didier Raoult, IHU-Méditerranée Infection, Marseille, France, and Aix Marseille Univ, IRD, AP-HM, MEPHI, Marseille, France, E-mails: gregory.dubourg@ap-hm.fr, jclagier@yahoo.fr, anthony.levasseur@univ-amu.fr, and didier.raoult@gmail.com. Anthony Levasseur, Aix Marseille Univ, IRD, AP-HM, MEPHI, Marseille, France, E-mail: anthony.levasseur@univ-amu.fr. Pierre-Edouard Fournier, IHU-Méditerranée Infection, Marseille, France, E-mail: jean-paul.casalta@wanadoo.fr.

REFERENCES

1. Weil AA, Ryan ET, 2018. Cholera: recent updates. *Curr Opin Infect Dis* 31: 455–461.
2. WHO, 2018. *Cholera Algeria. Diseases Outbreaks News*. Available at: <https://www.who.int/csr/don/14-september-2018-cholera-algeria/en/>. Accessed September 14, 2018.
3. Boucher Y, 2016. Sustained local diversity of *Vibrio cholerae* O1 biotypes in a previously cholera-free country. *mBio* 7: e00570–e00616.
4. Tarekul Islam M, Alam M, Boucher Y, 2017. Emergence, ecology and dispersal of the pandemic generating *Vibrio cholerae* lineage. *Int Microbiol* 20: 106–115.
5. Wallace C, 1976. Probable gallbladder infection in convalescent cholera patients. *Lancet* 289: 865–868.
6. Azurin JC, Kobari K, Barua D, Alvero M, Gomez CZ, Dizon JJ, Nakano EI, Suplido R, Ledesma L, 1967. A long-term carrier of cholera: cholera Dolores. *Bull World Health Organ* 37: 745–749.
7. Gomez NA, Leon CJ, Gutierrez J, 1995. Acute acalculous cholecystitis due to *Vibrio cholerae*. *Surg Endosc* 9: 730–732.
8. Asnis DS, Golub R, Bresciani A, 1996. *Vibrio cholerae* O1 isolated in the gallbladder of a patient presenting with cholecystitis. *Am J Gastroenterol* 91: 2241–2242.
9. West BC, Silberman R, Otterson WN, 1998. Acalculous cholecystitis and septicemia caused by non-O1 *Vibrio cholerae*: first reported case and review of biliary infections with *Vibrio cholerae*. *Diagn Microbiol Infect Dis* 30: 187–191.
10. Nishikawa M, Hamanaka Y, Suzuki T, 1989. A case report of acute obstructive suppurative cholangitis in a non-O-1 *Vibrio cholerae* biliary carrier. *Nihon Geka Hokan* 58: 155–161.
11. Peterson EM, Jemison-Smith P, de la Maza LM, Miller D, 1982. Cholecystitis: its occurrence with cholelithiasis associated with a non-O1 *Vibrio cholerae*. *Arch Pathol Lab Med* 106: 300–301.
12. Jesudason MV, Cherian AM, John TJ, 1993. Blood stream invasion by *Vibrio cholerae* O139. *Lancet* 342: 431.
13. Gordon M, 2001. Three cases of bacteremia caused by *Vibrio cholerae* O1 in Blantyre, Malawi. *Emerg Infect Dis* 7: 1059–1061.
14. Jabeen K, Siddiqui J, Zafar A, Shakoor S, Ali N, Zaidi AKM, 2010. *Vibrio cholerae* O1 bacteremia in Pakistan: analysis of eight cases. *Trans R Soc Trop Med Hyg* 104: 563–565.
15. Anani H, Abou Abdallah R, Chelkha N, Fontanini A, Ricaboni D, Mailhe M, Raoult D, Fournier P-E, 2019. Draft genome and description of *Merdibacter massiliensis* gen.nov., sp. nov., a new bacterium genus isolated from the human ileum. *Sci Rep* 9: 7931.